7. Discussion and conclusion

In this chapter a general view of different pathologies recovered in TB samples of T.O.C. will be reported. The aim is to outline the global health status of the sample concerning all skeletal pathologies analyzed per anatomical sites with a particular focus for TB.

7.1 Introduction

The recovered collection is constituted of 59 individuals, versus 80 quoted in Tedeschi's register (22 females and 37 males, versus 27 females and 53 males). Tab. 7.1 shows the general descriptive statistics, concerning age and job per genders, while the following Tab. 7.2 presents all recovered skeletal sites.

				lob mostly
	Age±SD	Older	Younger	Job mostly diffused
Μ	31,73±12,41	65	20	Farmer
F	30,44±11,28	53	18	Housewife

Only Zimmermann and Kelly (1982) report female sex slightly more predisposed to TB, while it is generally accepted that skeletal tuberculosis can affect individuals of all ages and both genders. For this reason we will lead our analysis considering the whole sample, while gender frequency will be considered only for specific diseases.

The same order of skeletal elements used for each form will be preserved.

7.2 Skeletal pathologies in T.O.C.

Skull and teeth

In total, 29 crania were recovered, 8 of which were found with their skullcaps apart and surely determinable. Only 1 skullcap (Individual 1588, F, 21yrs) has no correspondent remaining cranium. 33 mandibles are found: 21 connected with crania and 1 with skullcap (Individual 1588).

Fig. 7.1 gives a general view of the different non-pathological characteristics of all crania recovered, while Fig. 7.2 shows the pathological signs recovered.

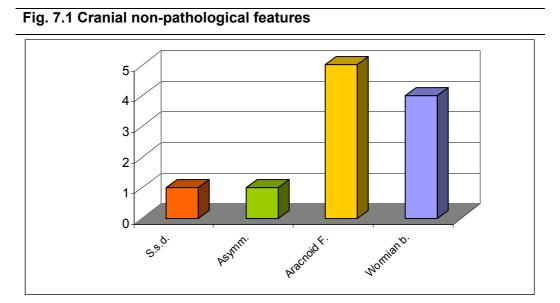

Sagittal suture depressed; Asymmetrical shape; Aracnoid Fovea; Wormian bones.

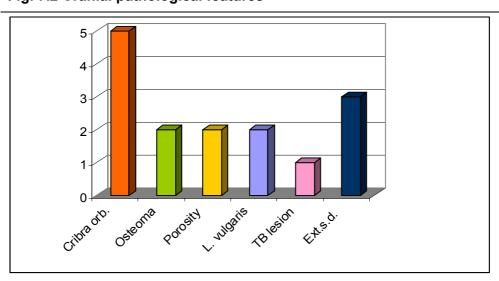

Fig. 7.2 Cranial pathological features

Cribra orbitalia; Osteomata; Porosity; Lupus vulgaris; TB lesion; External surface damaged.

Only one case of particular cranial suture is found (Individual 397, M, 64yrs) with a sagittal suture depressed. In general, there are 3 different types of sutures: depressed, flat, and raised (Capasso, 2001). No particular pathology is associated to these features, such as on cranial asymmetrical shape, on aracnoid foveae, and on wormian bones. Generally also the two reported osteomata (Individual 462, M, 20yrs; Individual 1457, M, 69yrs) are considered benign tumours.

Cribra orbitalia are detectable in 5 individuals: the following table (Tab. 7.2) shows the type of classification according to Knip (1971, cited by Campillo, 1994*a*).

Individual	Left orbital roof	Right orbital roof	Туре
459 (M, 26yrs)	x		а
470 (F, 18yrs)	Х	X	С
1437 (M, 26yrs)	Х	X	С
1438 (M, 31yrs)		X	С
1477 (M, 26yrs)	Х	X	b

Ortner (2008) highlights the importance of not attributing cribra orbitalia to a specific disease, such as anemia, because these orbital lesions may reflect a vascular response to chronic infection of the eye. In Individual 1477 (M, 26yrs), a porosity of cranial vault is also remarkable.

Different stages of osteoarthritis are found in 3 mandibles. In the temporomandibular joint of individual 1454 (M, 22yrs) and 1467 (F, 20yrs) osteoarthritis involves only the left condyles, while in Individual 1581 (M, 24yrs) both condyles have the typical pattern of lipping, porosity and eburneation. This pathology can be caused by stress factors such as chewing or the use of teeth as power tools (Capasso, 1999). No job information (itinerant, housewife, and farmer) can help to distinguish the real cause of these diseases.

Teeth are recovered in 34 individuals. The different dental marks found in T.O.C. are reported in Fig. 7.3.

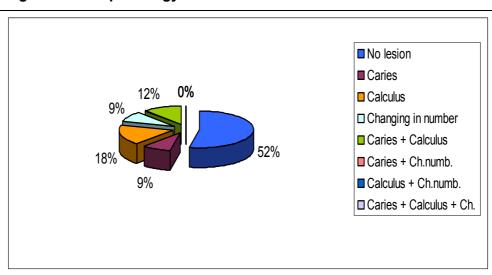

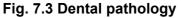

48% of all the individuals presents one of the following dental pathologies: caries, calculus or changing in teeth number. 21% of the samples shows caries evidence and the 30% shows calculus.

In 3 individuals (9% of all samples) some changing in teeth number are detected:

- Individual 594 (M, 42yrs): an extra tooth in maxilla bone;
- Individual 1579 (M, 28yrs): an extra tooth in incisor foramen;
- Individual 1438 (M, 31yrs): lacking of 2nd upper incisor.

Campillo (1994*b*), states that *hyperodontia* (individuals 594 and 1579) is a feature that can regard atrophic teeth (never canine) and it is more common in males than in females (as in the present cases). On the contrary, *hypodontia* (1438) is the absence or the atrophic size of teeth. This pathology can involve the 3rd molars, the 2nd incisors and the 2nd premolars and regards more females than males.

Generalized periodontitis or abscesses occur in 10 individuals, 27% of all the individuals recovered with cranium or mandible or both. Kerr (1998, cited by Ogden, 2008) observes that in all the three skeletal populations studied (prehistoric, medieval and 18th century AD) a small number of individuals (6-10%) had already widespread destructive periodontitis, while a contrasting group (5-17%) appeared to be virtually immune. Ogden (2008) reports that about 10% of individuals particularly susceptible to this pathology, a similar number resistant, while the vast majority are only moderately susceptible. The percentage in T.O.C. sample is higher than expected: surely, this pathology reflects the general health status of individuals affected with TB. Furthermore, as remembered in chapter 2, the identification of this dental disease in archaeological material is problematic, because signs of inflammatory pitting or new bone formation on the jaw bones are more likely to allow a positive diagnosis for this dental disorder.

<u>Spine</u>

The spine is recovered in 17 individuals (28%) and several features are noted. In table 7.4 all bipartite transverse foramens are reported.

Tab. 7.4 Bi	part	ite	fora	Ime	en tr	ans	svei	se								
	С	1	С	2	С	3	C	4	С	5	С	6	С	7	To	tal
Individual	R	L	R	L	R	L	R	L	R	L	R	L	R	L	Transverse Foramen	Vertebrae
1436											х	Х			2	1
1438									х	х					2	1
1439							х	х	х	х					4	2
1479					х	Х	х	х	х	х					6	3
1482	х														1	1
1583							х	х	х	х	х	х			6	3
1588													х	х	2	1
7individuals	1	-	-	-	1	1	3	3	4	4	2	2	1	1	19	10

As cited, the bipartite transverse foramen is an epigenetic variant, with totally non-pathological characteristic.

There are two other specific characteristics concerning the cervical vertebrae:

- Individual 1486 (M, 36yrs) shows the complete occipitalization of atlas. As noted before, this is one of the most common spinal anomalies with a general frequency around 1% (Aufderheide and Rodriguez-Martin, 1998).
- Individual 1477 (M, 26yrs) has total fusion of vertebra C6 with C7.

An injury is visible in Individual 1583 (M, 29yrs), in which T2 shows a trauma in the lamina.

The further features detected can be part of the tuberculosis evidences.

Ribs and sternum

Ribs are recovered in 16 individuals (27%) and sterna are 11 (19%). In all these cases, sterna are complete (manubrium, body and xiphoid process), and only in one case (Individual 1439, M, 35yrs) the manubrium is the only section recovered. A specific trauma is detected in the 5th left rib of Individual 1479 (M, 28yrs).

The other characteristics of these sites are due to general periostitis, part of tuberculosis evidences.

Shoulder

Scapulae recovered are 33; in 16 individuals (27%) both bones are present and only 1 shows only the left one. The clavicles recovered are 28; 12 individuals have both bones and 4 individuals have only 1 element. In total, 12 individuals present complete shoulders. The only remarkable pathological feature is periostitis that is part of TB evidence.

Arm and hand

Arm bones recovered are 30 humeri, 30 radii and 29 ulnae, with a total of 8 individuals with the entire arms available (1436, F, 21yrs; 1477, M, 26yrs; 1483, F, 50yrs; 1485, M, 43yrs; 1579, M, 28yrs; 1580, M, 25yrs; 1583, M, 29yrs; 1588, F, 21yrs). In detail, in 2 humeri the epigenetic variant of *olecranial foramen* is found (Individuals 1438, M, 31yrs and 1601, M, 25yrs), both on the left bone. Capasso (1999) reports that in 1921 Testut stated that in ancient human population this characteristic was more frequent than today showing data concerning French Neolithic (from 14% to 26%) versus current parigine data (from 4.1% to 4.7%). This frequency may confirm the idea that *olecranial foramen* is an arcaic mark allowing iper- extension of elbow.

For 13 Individuals (22%), hands are recovered (10 with both hands, 3 with only one hand), but only in 9 cases fingers are available to carry out the bone density assessment with Metriscan technique. As noted before, this technique tests the fingers of non-dominant hand; we hypothesized that left hand was non-dominant in all individuals. Unfortunately, the exam was carried out analyzing only 2 fingers (2nd and 3rd) versus the 3 required. The following table (Tab. 7.5) presents the results.

Individual		Age (years)	BMD (g/cm ²)	T-score	Z-score
1436	F	21	62.75	1.41	2.22
1437	М	27	81.28	4.83	N.D.
1439	М	35	48.26	-2.06	N.D.
1482	М	31	59.86	0.71	N.D.
1484	F	30	44.50	0.03	-0.20
1486	М	36	46.71	-2.45	N.D.
1487	F	27	61.52	3.41	3.53
1579	М	28	73.15	3.94	N.D.
1583	М	29	76.21	4.31	N.D.

Tab. 7.5 Metriscan results

As remembered in Chapter 6, this is the first time this new technique is used on osteological remains, thus similar data are not available to compare the results, the only data processing are the ones concerning the age: Fig. 7.3 shows the correlation of BMD with age by gender.

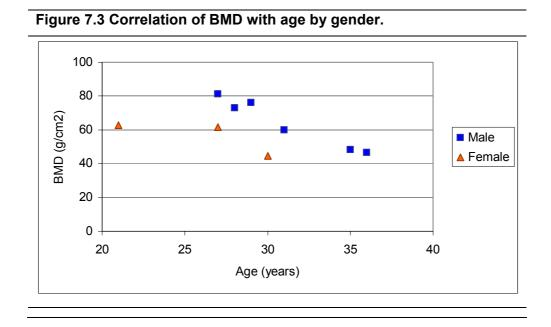

Although data collected are not enough to make a statistical analysis, the graphical representation seems to confirm the expected BMD decrease with age.

No individual shows a T-score less than -2.5 therefore, according to World Health Organization, our sample does not present osteoporotic disease.

Pelvis girdle

Sacrum is recovered in 9 individuals, while coccyx is found only in 2: in 468 (M, 33yrs) and in 1482 (M, 31yrs). In the former, the sacralization of coccyx is detectable. Aufderheide and Rodríguez-Martín (1998) report that the sacralization of the coccyx is a common malformation, more frequent in males than in females. Another common malformation noted is sacralization of L5 in individual 438 (F, 22yrs) and in 439 (F, 18yrs). As quoted in their personal forms, the same authors state that these types of anomalies occur in 3-5% of the population and two-thirds of them are the sacralization of L5. During sacralization, the anomalies in development of one or both of the transverse processes of the fifth lumbar vertebra may produce fusion with the base of sacrum, producing a "butterfly wing" appearance (Duthie and Bentley, 1987,

cited by Aufderheide and Rodríguez-Martín, 1998). The posterior view of individual 438 appears of this particular shape, while individual 439 presents a normal complete fusion of the elements.

In total, 23 coxal elements are found, belonging to 15 individuals (8 with both elements, 7 with only one element).

Aufderheide and Rodríguez-Martin (1998) remember that the dislocation of the hip can be caused by 3 malformations: 1) acetabulum (aplasia of the lunate surface), 2) femoral head and neck (ossification development of the femoral head is delayed) or 3) pelvis (its development is impared or assumed a vertical position in bilateral position). In the case of T.O.C., individual 470 (F, 18yrs), is plausible suggesting the aplasia of lunate surface of acetabulum. Unfortunately, the femurs are not found to confirm or reject this hypothesis. Except for this case of bilateral dislocation of hip, all pathologies noted concerning TB evidence.

Leg and foot

Table 7.6 shows the bones found concerning legs and feet.

Table 7.6 Legs and feet						
	Femur	Patella	Tibia	Fibula	Foot	
Number	41	26	13	33	30	
Individuals	32 (23 one, 9 both)	13	11 (9 one, 2 both)	18 (3 one, 15 both)	16 (2 one, 14 both)	

Only individual 1477 (M, 26yrs) presents complete both legs with their feet, all others individuals are lacking one long bone, at least.

In detail, the femurs show a variety of signs in both epiphyses, particularly in the proximal end. Table 7.7 reports the frequencies of these pathological markers.

Markers	Allen's fossa	Plaque	Poirier's fat	Charles' facet	Peritrochlear groove	Tibial imprint
Frequency	10 (24%)	7 (17%)	1 (2%)	1 (2%)	1 (2%)	1 (2%)
Position	Anterior superior margin of femoral neck	Nearby or covering Allen's fossa	Femoral head toward the anterior portion of neck	Articular surface of the medial epicondyle	Groove in the medial trochlear margin	Superio and medial to Charles facet in poplitera surface
Causes (Capasso, 1999)	Walking and running	Prolonged walking and running	Normal walking	Squatting posture	Squatting posture and prolonged standing or walking	Squattin posture

As reported before, each trait has a peculiar description:

- Allen's fossa can vary from a small depression to a large 1 cm² eroded area where cortical bone has been lost exposing underlying trabeculae that must be visible. Its rim may have a ridge or thickening around it, reminiscent of an inflammatory response (Finnegan, 1978);
- Plague formation is scored as present when an overgrowth or bone scar can be defined extending from the area of Poirier's facet on the femoral head on to the femoral neck where it often surrounds or covers Allen's fossa (Finnegan, 1978);
- Poirier's facet is produced by the extension of the articular surface of the femoral head onto the anterior surface of the neck. It is necessarily smooth, however slight, bulging off the articular surface of the femoral

head toward the anterior portion of the femoral neck (Finnegan, 1978, Capasso, 1999);

- Charles' facet originates superior to the articular surface of the medial epicondyle and extends proximally to the adductor tubercle (Finnegan, 1978);
- Peritrochlear groove is a gutter formed by the medial trochlear margin which may become converted into a tunnel in periarticular osteoarthritis (Capasso, 1999);
- Tibial imprint is a depression found superior and medial to Charles' facet on the posterior aspect of the distal femoral diaphysis. It is especially present above the medial condyle, but it may also be on the lateral (Capasso, 1999).

In particular, Allen's fossa and its development in a plaque occur in 17 individuals (41%), as shown in table 7.8.

Allen's fossa	Plaque	Allen's fossa and plaque
8	5	2
402 – M, 37yrs, butcher;	657 – F, 27yrs, housewife;	468 – M, 33yrs, employee;
458 – M, 60yrs, farmer;	411 – M, 33yrs, porter;	1584 – M, 24yrs, blacksmith
1438 – M, 31yrs, blacksmith;	432 – F, 33yrs, housewife;	
1483 – F, 50yrs, housewife;	1440R and L –M, 31yrs,	
1484 – F, 30yrs, farmer;	postman.	
1581 – M, 24yrs, farmer;		
1586 – F, 19yrs, housewife;		
1601 – M, 25yrs, carpenter.		

Tab.	7.8	Allen's	fossa	and	plaque
------	-----	---------	-------	-----	--------

No job results particularly relevant to associate it with femur markers, although most of them were manual labourers. It is interesting to note that the individual 1440 was a postman and consequently for his job he was a great walker: he shows extremely well formed plaque formations in both femurs.

Individual 454 (F, 33yrs, housewife) presents 3 different femur markers (Charles' facet, tibial imprint and peritrochlear groove): all of them agree with squatting as possible occupational activity. Unfortunately, no other bone is recovered to confirm this particular aspect and the general job referred does not complete the information.

The periostitis is the most common marker in femoral remains, but in this particular sample it can be considered as TB evidence.

7.3 TB evidences in T.O.C.

Skull and teeth

In the 29 crania recovered, only one case (individual 1457, M, 69yrs) presents a typical TB lesion in the parietal bone. Its characteristics agree with lesion descriptions of several authors, Ortner (2008); Hackett (1976), cited by Roberts and Buikstra, (2003); Aufderheide and Rodríguez-Martin (1998); Ortner and Putschar (1985); Steinbock (1976):

- o lesion is in the parietal bones;
- \circ $\,$ lesion shows a circle shape of about 2 cm in diameter;
- \circ lesion is larger in the inner table than in the outer;
- lesion margin shows active resorption;
- \circ in adults, the cranial vault lesion is almost always solitary.

All authors agree on the rarity of cranial injury (with percentages from 0.1% to 2%) and on the young age of individuals, although Ortner (2008) reports an example case of a destructive lesion in a modern female, age 55 years.

Individual 1588 (M, 21yrs) shows, along the internal sagittal suture, new bone formation which is indicated as TB-induced meningitis by Roberts and Buikstra (2003).

Two individuals show some particular lesions that could be caused by lupus vulgaris. In particular, individual 594 (M, 42yrs) and individual 1490 (F, 28yrs) present a slight adsorption of the tissue close to nasal hole. The lupus vulgaris is a pathology characteristic of young age, before 20 years old, and it persists throughout life as Roberts and Buikstra (2003) remember. Like leprosy and treponematosis, TB can cause bone destruction of the rhinomaxillary region (Ortner, 2008).

<u>Spine</u>

Vertebral lesion is the most typical representation of skeletal TB. The following figure (Fig. 7.2) shows the vertebral TB lesions recovered in T.O.C. sample.

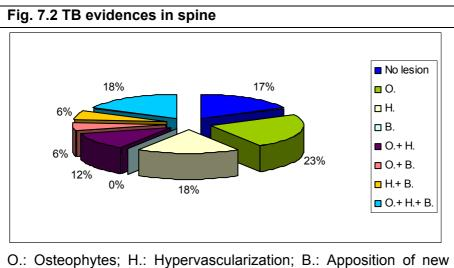

bone tissue.

In total the spines recovered are 17 and 14 show TB evidences versus only 3 without lesion. 18% present all the three characteristic injuries recovered: osteophytes, hypervascularization and apposition of new bone tissue. In

T.O.C. sample the hypervascularization is associated with other typical TB evidences: in 53% of total spines and in 63% of pathological spines. These results could support the idea that hypervascularization is caused by TB disease, although it is part of the MOLAT, without the general agreement of the paleopathologists.

Ribs and sternum

Although the periostitis is a non-specific inflammatory reaction, some authors consider it an additional diagnostic criterion for tuberculosis and that should be included in the modern clinical literature (Roberts *et al.*, 1998). In T.O.C. samples, only 5 of 16 individuals (31%) with ribs show periostitis. This result can not support the sure evidence that these periostitis markers are caused by TB, as Pfeiffer (1991) claimed that it could rather be interpreted as a non-specific indicator of chronic respiratory disease stress within a population.

Only one of 11 sterna (individual 1486, M, 36yrs) presents a serpentine remodelling of tissue due to an inflammatory reaction.

The histological analyses (Haematoxylin-Eosin and Masson Tricromic stain) carried out in 8 individuals show a rarefaction of trabecular tissue with a proceeding similar to osteoporosis.

Shoulder

In 5 of 33 scapulae and 1 of 28 clavicles recovered, signs of inflammatory reaction are present with sharply demarcated erosive marks. In these particular individuals (1477, M, 29yrs; 1479, M, 28yrs; 1484, F, 30yrs; 1580, M, 25yrs; 1584, M, 24yrs; 1601, M, 25yrs), the TB evidences are widespread in many other anatomical sites. Although the involvement of the shoulder is much less common than that of the other joints (hip or knee), in these cases we can consider the shoulder signs as due to TB.

Arm and hand

Concerning arms, only the individual 1584 (M, 24yrs) shows evident bone changes due to periostitis in both ulnae. This individual shows strong periostitis in all long bones recovered, therefore this sign in ulnae can be considerated a TB evidence.

Pelvis girdle

In the following table (Tab. 7.9) data of acetabular fossae damaged are reported.

ab. 7.9 Acetabular f		
	Acetabu	lar fossa
Individual	Right	Left
403		Х
422	Х	Х
439	Х	
445	Х	Х
461	Х	
935	Х	
6 of 15 individuals	5 of 5 found remains	3 of 4 found remains

Literature reports that hip joint represents 20% of the cases of skeletal involvement. Messner (1987, cited by Aufderheide and Rodríguez-Martin, 1998) states that tuberculous bacilli can escape from capillaries located in the synovial membrane, in the acetabulum or in proximal femur. Unfortunately, in T.O.C. only one femur of the joints with pathological signs is present, therefore we can not complete the study about TB signs in the hip.

Leg and foot

34 of the analyzed individuals present at least one of femur or tibia. 26% show TB involvement of the knee joint. Data reported in literature (Aufderheide and

Rodríguez-Martin, 1998; Ortner and Putschar, 1985) agree with a percentage of 16% which is 10% lower than our results.

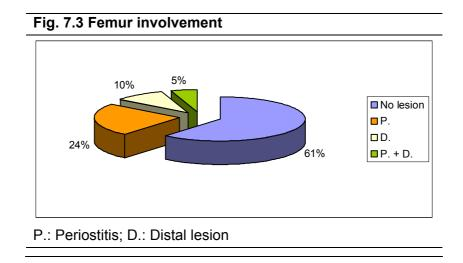

Data about femur TB lesions are presented in Fig. 7.3.

Generally, periostitis alone can not be considered one of major diagnostic criteria for TB, since it is a non-specific infection disease. Only within a general pattern of pathological signs, we can consider it as a TB marker. In our study, about 30% of the recovered femure show periostitis.

In particular, in individuals with more complete skeletons (1439, M, 35yrs; 1482, M, 31yrs; 1485, M, 43yrs; 1584, M, 24yrs; 1588, F, 21yrs; 1601, M, 25yrs), periostitis can be considered a TB marker, since they all show different widespread signs of the pathology (i.e. spine involvement).

Histological analyses carried out in long bones of 8 individuals show the primary and secondary lamellae, particularly in the external rim.

7.4 Conclusion

During this research, for the first time T.O.C. was ordered and analyzed with traditional and modern techniques. This collection could be a potential source of information, but it was unknown till now.

Some characteristic TB evidences, that are part of MOLAT, have been studied for their diagnostic value. Our results could support the idea that vertebral hypervascularization is caused by TB disease: in T.O.C. sample it is associated with other typical TB evidences and it has been found in 53% of total spines and in 63% of spines with pathological evidences. In T.O.C. samples, only 5 of 16 individuals (31%) with ribs show periostitis. This result can not support the sure evidence that periostitis is caused by TB, as Pfeiffer (1991) claimed that it could rather be interpreted as a non-specific indicator of chronic respiratory disease stress within a population.

The histological analyses emphasized several unknown aspects concerning histology of ancient remains, i.e. the remodelling shown with haematoxylineosin and tricromic stain technique.

The molecular tests demonstrate the presence of mycobacterium on the osteological samples analyzed, although they were partial and limited as the osteological collection was used for didactical purposes by different researchers during these years and the perfect idea of a "virgin bone" is extremely distant to our sample situation.

Also densitometry, that is carried out with the new technique of Metriscan, appears a potential instrument for further investigations.

In conclusion, many considerations were formulated to create the basis for further and deepened investigations not only to study TB individuals, but also to amplify the study with other skeletal pathologies described as causes of death (i.e. syphilis). In particular, molecular and morphological analyses should be furtherly considered. PhD Thesis Marta Giacon – Chap. 7

References

Α

- Ambrose S. H. and Krigbaum J., 2003, Bone chemistry and bioarchaeology. Journal of Anthropological Archaeology, 22: 193-199.
- Arriaza B. T., Wilmar S., Aufderheide A. C. and Holcomb T. A., 1995, Pre-Columbian tuberculosis in Northern Chile: Molecular and skeletal evidence. American Journal of Physical Anthropology, 98 (1): 37-45.
- Ascenzi A. and Mottura G., 1976, *Trattato di Anatomia Patologica per il medico pratico*. Vol. II, ed. UTET. p. 1510-1515.
- Aufderheide A. C. and Rodríguez-Martin C., 1998, The Cambridge Encyclopedia of Human Paleopathology. Cambridge University Press, pp. 478.

В

- Barnes E., 2005, *Diseases and Human Evolution*. University of New Mexico Press. Chapter IX.
- Barnes I. and Thomas M. G., 2006, Evaluating bacterial pathogen DNA preservation in museum osteological collection. Proceedings of the Royal Society, 273: 645-653.
- Baron H., Hummel S. and Herrmann B., 1996, *Mycobacterium tuberculosis* Complex DNA in Ancient Human Bones. Journal of Archaeological Science, 23: 667-671.
- Bass W. M., 1987, Human Osteology. A Laboratory and Field Manual. Missouri Archaeological Society, Special Publication, pp. 310.
- Bathurst R. R. and Barta J. L., 2004, Molecular evidence of tuberculosis induced hypertrophic osteopathy in a 16th-century Iroquoian dog. Journal of Archaeological Science, 31: 917–925.
- Bellamy R., Ruwende C., Corrah T., MAcAdam K. P. W. J., Wittle H. C. and Hill A., 1998, Variations in the NRAMP1 gene and susceptibility to tuberculosis in West Africans. The New England Journal Medicine, 338: 640-644.

- Bigi A., Cojazzo G., Panzavolta S., Ripamonti A., Roveri N., Romanello M., Noris Suarez K. and Moro L., 1997, Chemical and Structural Characterization of the Mineral Phase from Cortical and Trabecular Bone. Journal of Inorganic Biochemistry, 68: 45-51.
- Bouwman A. S. and Brown T. A., 2005, The limits of biomolecular palaeopathology: ancient DNA cannot be used to study venereal syphilis. Journal of Archaeological Science, 32: 703-713.
- Buikstra J. E., 1976, *The Caribou Eskimo: General and specific disease.* American Journal of Physical Anthropology, 45 (3): 351-367.

С

- Campillo D., 1994(a), Paleopatología. Los primeros vestigios de la enfermedad. Primera parte. Colección Histórica de Ciencias de la Salud/n.4. Fundación Uriach 1838, pp. 167.
- Campillo D., 1994(b), Paleopatología. Los primeros vestigios de la enfermedad. Segunda parte. Colección Histórica de Ciencias de la Salud/n.5. Fundación Uriach 1838, pp. 123.
- Canci A., Minozzi S. and Borgognini S., 1996, New evidence of tuberculous spondylitis from Neolithic Liguria (Italy). International Journal of Osteoarchaeology, 6: 497-51.
- Capasso L., Verginelli F., Caramiello S., Palmirotta R., D'Anastasio R. And Mariani-Costantini R., 1999, Identificazione e diagnosi molecolare di condizioni patologiche in reperti scheletrici umani antichi. In Rollo F., (ed.), Il DNA nello studio dei resti umani antichi. Medical Books, pp. 104.
- Capasso L., 2001, I fuggiaschi di Ercolano. Paleobiologia delle vittime dell'eruzione vesuviana del 79 d.C. Roma:"L"ERNA" di Bretschneider", pp. 1089.
- Capasso L., 2002, *Principi di Storia della Patologia Umana*. Roma: SEU.
- Caramelli D. and Lari M., 2004, *II DNA antico*. Angelo Pontecorboli Editore, pp. 160.
- Clarke N. G. and Hirsh R. S., 1991, *Physiological, Pulpal, and Periodontal Factors Influencing Alveolar Bone*. In: Kelly M. A. and Larsen C. S., 1994, (ed.), *Advances in Dental Anthropology*. Wiley-Liss, Inc., New York, N.Y., p 241-266.
- Cohen M. N., Wood J. W. and Milner G. R., 1994, *The Osteological Paradox Reconsidered*. Current Anthropology, 35 (5): 629.

- Consensus Conference, 2001, Osteoporosis Prevention, Diagnosis, and Therapy. NIH Consensus Development Panel on Osteoporosis Prevention, Diagnosis, and Therapy. JAMA, February 14, 285 (6): 785-795.
- Cook S. M., Bartos R. E., Pierson C. C. and Frank T. S., 1994, Detection and characterization of atypical Mycobacteria by the polymerase chain reaction. Diagnostic Molecular Pathology, 3 (1): 53-58.
- Corrain C., 1988, *Emilio Tedeschi:* 1860-1931. Antropologia Contemporanea, 11 (1-2): 76-77.
- Cox M., 2000, Ageing adults from the skeleton. In Cox M. & Mays S. (eds), Human Osteology in Archaeology and Forensic Science. Greenwich Medical Media Ltd., pp.522.

DΕ

- Daniel T. M., 2000, The origins and pre-colonial epidemiology of tuberculosis in the Americas: can we figure them out? International Journal Tubercle and Lung Disease, 4: 395–400.
- Dastugue J. and Gervais V., 1992, Paleopathologie du squelette humain. Société Nouvelle Des Éditions Boubée, Paris, pp. 253.
- Denys C., 2002, Taphonomy and Experimentation. Archaeometry, 44 (3): 469-484.

F

- Finnegan M., 1978, *Non metric variation of the infra-cranial skeleton*. Journal of Anatomy, 125: 23-37.
- Fletcher H. A., Donoghue H. D., Taylor G. M., van der Zanden A. G. M. and Spigelman M., 2003, *Molecular analysis of Mycobacterium tuberculosis DNA from a family of 18th century Hungarians*. Microbiology, 149: 143-151.
- Freeth C., 2000, Dental health in British antiquity. In Cox M. & Mays S. (eds), Human Osteology in Archaeology and Forensic Science. Greenwich Medical Media Ltd., p. 522.
- Frieden T. R., Sterling T. R., Munsiff S. S., Watt C., J. and Dye C., 2003, *Tuberculosis*. The Lancet; 362: 887-899. DOI: 10.1016/S0140-6736(03)14333-4.

- Fornaciari G., 2008, *Appunti di "Paleopatologia" a.a.2005/2006*. Web Site http://www.paleopatologia.it
- •

G

- Goldfeld A. E., Delgado J. C., Thim S., Bozon M. V., Uglialoro A. M., Turbay D., Cohen C., and Yunis E. J., 1998, Association of an HLA-DQ allele with clinical tuberculosis. Journal American Medical Association, 279: 226-228.
- Goodman A. H., Armelagos G. J., and Rose J. C., 1980, Enamel Hypoplasia as Indicators of stress in three prehistoric populations from Illinois. Human Biology, 52 (3): 515-528.
- Grauer A. L., (ed.), 1995, *Bodies of evidence. Reconstructing history through skeletal analysis.* Wiley-Liss, Inc., USA, pp.147.

HIJ

- Haas C. J., Zink A., Molnar E., Szeimies U., Reischl U., Marcsik A., Ardagna Y., Dutour O., Pálfi G., and Nerlich A. G., 2000, *Molecular Evidence for Different Stages of Tuberculosis in Ancient Bone Samples from Hungary*. American Journal of Physical Anthropology, 113: 293–304.
- Haglund W. D. and Sorg M. H. (eds.), 1997, Forensic Taphonomy. The Postmortem Fate of Human Remains. CRC Press LLC, USA, pp. 636.
- Haglund W. D. and Sorg M. H. (eds.), 2002, Advances in Forensic Taphonomy. CRC Press LLC, USA, pp. 507.
- Hauser G. and De Stefano G.F. (eds), 1989, *Epigenetic Variants of the Human Skull*. Schweizerbart-Stuttgart, pp.301.
- Hershkovitz I., Greenwald C. M., Latimer B., Lyman M. J., Wish-Baratz, S., Eshed V., Dutour O. and Rothschild B. M., 2002, Serpens Endocrania Symmetrica (SES): A New Term and a Possible Clue for Identifying Intrathoracic Disease in skeletal Populations. American Journal of Physical Anthropology,118: 201-216.
- Hedges R. E. M., 2002, Bone diagenesis: an overview of processes. Archaeometry, 44 (3): 319–328.
- Hill A. V. S., Sanchez-Mazas A., Barbujani G., Dunston G., Excoffier L., Hancock J., Klein J., Meyer U. A., Motulsky A. G., Presiuttini S., Wishart W. L. and Langaney A., 1999, *Human genetic variation and its impact on*

public health and medicine. In Stearns C. Stephen (ed.), Evolution in Health & Disease. Oxford University Press, pp.62-77.

- Hillson S., 1996, *Dental Anthropology*. University Press, Cambridge, U.K., pp. 373.
- Hunt D. R. and Albanese J., 2005, *History and Demographic Composition* of the Robert J. Terry Anatomical Collection. American Journal of Physical Anthropology, 127: 406-417.
- Hunt D. R., 2008, *The Robert J. Terry Anatomical Skeletal Collection*. Web Site of Smithsonian National Museum of Natural History, http://anthopology.si.edu/cm/terry.htm
- Hrdlička A., 1937, Biographical Memoir of George Sumner Huntington. Presented to the Academy at the Annual Meeting. National Academy of Sciences, Biographical Memoirs, Vol. XVIII – Eleventh Memoir.

Κ

- Kelley M. A. and El-Najjar M., 1980, Natural Variation and Differential Diagnosis of Skeletal Changes in Tuberculosis. Americal Journal of Physical Anthropology, 52: 153-167.
- Kelley M. A. and Micozzi M. S., 1984, *Rib lesions in chronic pulmonary tuberculosis*. American Journal Physical Anthropology, 65: 381-386.
- Kelly M. A. and Larsen C. S., 1994, (ed.), Advances in Dental Anthropology. Wiley-Liss, New York, N.Y., p 389.

L

- Langsjoen O., 1998, Diseases of the dentition. In: Aufderheide A. C. and Rodriguez-Martin C., The Cambridge Encyclopedia of Human Paleopathology. Cambridge University Press, pp.478.
- Lichetenstein L., 1976, Malattie delle ossa e delle articolazioni. Verducci Editore, pp. 328.

Μ

 Mackowiak P. A., Tiesler Blos V., Aguilar M. and Buikstra E. J., 2005, On the Origin of American Tuberculosis. Clinical Infectious Diseases, 41: 515– 8.

- Maczel M., 2003, On the traces of tuberculosis. Diagnostic criteria of tuberculous affection of the human skeleton and their application in Hungarian and French Anthropological Series. PhD Thesis, University of La Méditerranée – France and University of Szeged – Hungary.
- Marcsik A., Molnár E. and Szathmáry L., 2006, *The antiquity of tuberculosis in Hungary: the skeletal evidence* Mem Inst Oswaldo Cruz, Rio de Janeiro, Vol. *101* (Suppl. II): 67-71.
- Marson P. and Rippa Bonati M., 2003, *Paleopatoloiga Reumatologica Oggi.* Reumatismo, 55 (1): 1-4.
- Mays S. and Cox M., 2000, Sex determination iin skeletal remains. In Cox M. & Mays S. (eds), Human Osteology in Archaeology and Forensic Science. Greenwich Medical Media Ltd., pp. 522.
- Mays S., Taylor G. M., Legge A.J., Young D.B. and Turner-Walker G., 2001, Paleopathological and biomolecular study of tuberculosis in a medieval skeletal collection from England. American Journal of Physical Anthropology, 114 (4): 298-311.
- Mays S. and Taylor G. M., 2002, Investigation of the link between visceral surface rib lesions and tuberculosis in a medieval skeletal series from England using ancient DNA. American Journal of Physical Anthropology, 119: 27-36.
- Mays S., 2008, Radiography and Allied Techniques in the Palaeopathology of Skeletal Remains. In: Pinhasi R. and Mays S., 2008, (eds) Advances in human Paleopathology. John Wiley & Sons Ltd., England. pp. 389.
- Mohammadi A. and Howell J. M., 2007, Sternal tuberculosis. The Journal of Emergency Medicine, Oct. 31

Ν

 Nowell A. and d'Errico F., 2007, The Art of Taphonomy and the Taphonomy of Art: Layer IV, Molodova I, Ukraine. Journal of Archaeological Method and Theory, 14 (1): 1-26.

0

 Ogden A., 2008, Advances in the Palaeopathology of Teeth and Jaws. In: Pinhasi R. and Mays S. (eds), Advances in human Paleopathology. John Wiley & Sons Ltd., West Sussex, England. pp. 389

- Ortner D. J., 2008, Differential Diagnosis of Skeletal Lesions in Infectious Disease. In: Pinhasi R. and Mays S. (eds), Advances in human Paleopathology. John Wiley & Sons Ltd., West Sussex, England, pp. 389.
- Ortner D. J. and Putschar W. G. J., 1985, *Identification of Pathological Conditions in Human Skeletal Remains*. Smithsonian Institution Press Washington D.C., pp. 488.
- O'Rourke D. H.,. Geoffrey H. M. and Shawn W C., 2000, Ancient DNA Studies in Physical Anthropology. Annual Review of Anthropology, 29: 217-242.

ΡQ

- Peck J. J. and Stout S. D., 2007, *Intraskeletal Variability in Bone Mass*. American Journal of physical Anthopology, 132: 89-97.
- Pijoan C. MA., Mansilla J., Leboreiro I., Lara V.H. and Bosch P., 2007, Thermal alterations in archaeological bones. Archaeometry, 49 (4): 713-727.
- Pinhasi R. and Mays S., 2008, (eds) Advances in human Paleopathology. John Wiley & Sons Ltd., West Sussex, England. pp. 389.

R

- Rizzi J., 2008, Web Site www.rizziarcheologia.it
- Roberts C, Lucy D. and Manchester K. 1994, *Inflammatory lesions of ribs:* an analysis of the Terry Collection. American Journal Physical Anthropology, 95: 169–182.
- Roberts C. A., Boylston A., Buckley L., Chamberlain A. C. and Murphy E. M., 1998, *Rib lesions and tuberculosis: the palaeopathological evidence*. Tubercle and Lung Disease, 79 (1): 55–60.
- Roberts C., 2000, Infectious disease in biocultural perspective: past, present and future work in Britain. In Cox M. & Mays S. (eds), Human Osteology in Archaeology and Forensic Science. Greenwich Medical Media Ltd., pp. 522.
- Roberts C. and Manchester K., 2001, *The archaeology of disease* Second Edition, Sutton Publishing, pp. 243.

- Roberts C. A. and Buiksta J. E., 2003, *The bioarchaeology of tuberculosis*. A Global View on a Reemerging Disease. University Press of Florida, U.S.A., pp. 343.
- Roberts S. J., Smith C. I., Millard A. and Collins M. J., 2002 The taphonomy of cooked bone: characterizing boiling and its physico-chemical effects. Archaeometry, 44 (3): 485-494.
- Rocha M. A., 1995, Les collections ostéologiques humaines identifiées du Musée Anthropologique de l'Université de Coimbra. Antropol Port 13: 7-38.
- Rogers J. and Waldron T., 1995, A field Guide to Joint Disease in Archaeology. John Wiley & Sons Ltd, pp.119.
- Roschger P., Fratzl P., Eschberger J., and Klaushofer K., 1998, Validation of Quantitative Backscattered Electron Imaging for the Measurement of Mineral Density Distribution in Human Bone Biopsies. Bone, 23 (4): 319– 326.
- Roschger P., Paschalis E. P., Fratzl, P. and Klaushofer K., 2007, Bone mineralization density distribution in health and disease. Bone, 42 (3):456-66.

S

- Sandison A. T., 1967, Sir Marc Amand Ruffer (1959-1917): pioneer of palaeopathology. Medical History, April, 11 (2): 150-156.
- Santos A. L. and Roberts C. A., 2001. A picture of tuberculosis in young Portuguese people in the earlier 20th century. A multidisciplinary study of the skeletal and historical evidence. American Journal of Physical Anthropology, 115: 38-49.
- Santos A. L. and Roberts C. A., 2006, Anatomy of a serial killer: Differential diagnosis of tuberculosis based on rib lesions of adult individuals from the Coimbra identified skeletal collection, Portugal. American Journal of Physical Anthropology, 130, (1):38-49.
- Sartori L., Orlando M.R., Musacchio E., Silva-Netto F., Maggi S., Realdi G., 2006. Radiographic absorptiometry as a pre-screening approach for the osteoporotic patient's evaluation. International Society for Clinical Densitometry Annual Meeting, San Diego (USA), feb 1-4, 2006: 196, B49.
- Schultz M., 2001, Paleohistopathology of Bone: A New Approach to the Study of Ancient Diseases. Yearbook of Physical Anthropology, 44:106– 147.

- Stead W. W., Senner J. W., Reddick W. T. and Lofgren J. P., 1990, Racial differences in susceptibility to infection by Mycobacterium tuberculosis. The New England Journal Medicine, 322: 422-427.
- Stearns C. S. (ed.), 1999, Evolution in Health & Disease. Oxford University Press, pp. 328.
- Steele D. G. and Bramblett C. A., 2000, *The Anatomy and Biology of the Human Skeleton*. Texas A&M University Press, pp. 10-19.
- Steinbock R. T., 1976, Paleopathological diagnosis and interpretation. Bone diseases in acient human population. Charles C. Thomas Publisher – Springfield Illinois, pp. 170-190.
- Stirlanda A. and Waldron T., 1990, The earliest cases of tuberculosis in Britain. Journal of Archaeological Science, 17 (2): 221-230.
- Sorg M. H. and Haglund W. D., 2002, Advancing Forensic Taphonomy: Purpose, Theory and Process. In: Haglund W. D. and Sorg M. H. (eds.), Advances in Forensic Taphonomy. CRC Press LLC, USA, pp. 507.
- Sousa A. O., Salem J. I., Lee F. K., Verçosa M. C., Cruaud P., Bloom B. R., Lagrange P. H., and David H. L.,1997, *An epidemic of tuberculosis with a high rate of tuberculin anergy among a population previously unexposed to tuberculosis, the Yanomami Indians of the Brazilian Amazon*. Proceedings of the National Academy of Sciences of the United States of America, USA, Medical Sciences, 94: 13227–13232.
- Suzuki T., Fujita H. and Choi J. G., 2008, Brief Communication: New Evidence of Tuberculosis From Prehistoric Korea-Population Movement and Early Evidence of Tuberculosis in Far East Asia. American Journal of Physical Anthropology, 136 (3): 357-360.

Т

- Taylor M. G., Goyal M., Legge A. J., Shaw R. J., and Young D., 1999, Genotypic analysis of Mycobacterium tuberculosis from medieval human remains. Microbiology, 145: 899 – 904.
- The Cleveland Museum of Natural History, 2006, *History of the Hamann-Todd Osteological Collection.*, Web Site of Section of Physical Anthropology http://www.cmnh.org/site/

U

 The UniProt Consortium, The Universal Protein Resource (UniProt) Nucleic Acids Researce, 35: 193-197. University of Toronto, 2001, A Brief History of Anthropology at University of Toronto, Web Site University of Toronto, Department of Anthropology, http://www.chass.utoronto.ca/anthropology/history.htm

V

van Crevel R., Ottenhoff T. H. M. and van der Meer1 J. W. M., 2002, *Innate Immunity to Mycobacterium tuberculosis*. Clinical Microbiology Reviews, 15 (2): 294–309.

WΧ

- Waldron H. A., 2000, The study of the human remains from Nubia: the contribution of Grafton Elliot Smith and his colleagues to palaeopathology. Medical History, 44 (3): 363-388.
- Waldron Tony and Rogers Juliet, 1990, An Epidemiologic Study of Sacroiliac Fusion in Some Human Skeletal Remains. American Journal of Physical Anthropology, 83:123-127.
- White T. D. and Folkens P. A., 2005, *The Human bone Manual*. Elsevier Academic Press, p. 464.
- White T. D. and Folkens P. A., 2000, *Human Osteology*. Academic Press, USA, 563.
- Whittaker D., 2000, Ageing from the dentition. In Cox M. & Mays S. (eds), Human Osteology in Archaeology and Forensic Science. Greenwich Medical Media Ltd., p. 522.
- Wood J. W., Milner G. R., Harpending H. C., and Weiss K. M., 1992, The Osteological Paradox: Problems of Inferring Prehistoric Health from Skeletal Samples. Current Anthropology 33 (4): 343-370.
- Wilkinson R. J, Llewelyn M., Tossi Z., Patel P., Pasvol G., Lalvani A., Wright D., Latif M. and Davidson R. N., 2000, *Influence of vitamin D deficiency and vitamin D receptor polymorphisms on tuberculosis among Gujarati Asians in west London: a case-control study.* The Lancet, 355 (9204): 618-621.

Υ

 Yerramshetty J.S. and Akkus O., 2007, The associations between mineral crystallinity and the mechanical properties of human cortical bone. Bone, 42 (3): 476-482.

Ζ

- Zimmerman M. R and Kelly M. A. (eds.), 1982, Atlas of Human Paleopathology. Praeger Publishers, New York.
- Zink A. R., Sola C., Reischl U., Grabner, W., Rastogi N., Hans Wolf, and Nerlich A. G., 2003, *Characterization of Mycobacterium tuberculosis Complex DNAs from Egyptian Mummies by Spoligotyping*. Journal of Clinical Microbiology, 41: 359-367.
- Zink A. R., Grabner W. and Nerlich A. G, 2005, Molecular identification of human tuberculosis in recent and historic bone tissue samples: The role of molecular techniques for the study of historic tuberculosis. American Journal of Physical Anthropology, 126 (1): 32-47.